Evaluating the Refraction Results of Patients who had Combined Phacoemulsification-pars Plana Vitrectomy and Internal Limiting Membrane Peeling for Idiopathic Macular hole or Idiopathic Epiretinal Membrane

Hakan Baybora¹

ABSTRACT

Purpose: Although cataracts can be seen after pars plana vitrectomy, also be seen with vitreomacular interface pathologies such as a macular hole and epiretinal membrane. Since this may cause difficulties in imaging the surgical field, cataract surgery combined with surgery for primary pathology may be required. With the development of small incision microsurgical techniques and more precise biometric measurements, results close to emmetropic can be obtained today. Since internal limiting membrane peeling is performed together in hole and ERM surgery, we planned this study to investigate whether there is a significant difference between the final refraction and the refraction of non -complicated phacoemusification performed control group. Also, we wanted to find any difference between expected and final refraction in our study group

Materials and methods: Retrospective combined phacoemulsification - Pars plana vitrectomy-internal limiting membrane peeling 33 macular holes and 10 epiretinal membrane patients and 43 control patients with the only phacoemulsification were included in the study. Intraocular lens power to be implanted was measured by low coherence interferometry. Comparison of expected postoperative refraction with result refraction Wilcoxon test and comparison with the control group was performed with the Mann-Whitney U test.

Results: There was no significant difference between the combined surgery group and the control group refraction results (p = 0.41, p > 0.05) and also between expected refraction and final refraction in the surgery group (p = 0.16, p > 0.05).

Conclusion: In such vitreoretinal interface problems requiring combined surgery, the expected refraction after surgery is similar to routine phacoemulsification surgery.

Keywords: Macular holes, Epiretinal membrane, Vitrectomy, cataract.

INTRODUCTION

Pars plana vitrectomy and internal limiting membrane (ILM) peeling surgery with gas tamponade is an effectice surgery for idiopathic macular hole and epiretinal membrane treatment (ERM).^{1,2} Cataract is a frequent complication seen after vitreous surgery.³ However, it can also be seen together with vitreoretinal interface pathologies and may impair the visibility of the surgical field⁴. Advances in small incision cataract surgery increased successive refractive results and is also safer

1- Ophthalmologist, MD, Basaksehir City Hospital, Ophthalmology Department, İstanbul, Turkey than before.⁵ Most of the ocular biometry devices measure the axial length from the apex of the cornea to the internal limiting membrane. At the same time, after ILM peeling patients may be more myopic.^{6,7} Therefore, in this study, our goal was to compare the final refractions with standard non complicated cataract surgery group and the macular hole and ERM patients who underwent combined cataractpars plana vitrectomy and ILM peeling surgery whose intraocular lens (IOL) measurements were made using low coherence interferometry based biometry device.

Ret-Vit 2021; 30:163-166 DOİ: 10.37845/ret.vit.2021.30.28 **Correspondence Adress:** Hakan Baybora Basaksehir City Hospital, Ophthalmology Department, İstanbul, Turkey **Phone:** +90 532 621 5561 **E-mail:** byretin@gmail.com

Received: 11.11.2020

Accepted: 18.01.2021

MATERIALS AND METHODS

Retrospectively, 43 patients, 33 of them diagnosed as the macular hole and 10 of them were idiopathic ERM, were included in the study. For the control group, 43 cataract patients who were had standard phacoemulsification and in the bag hydrophobic acrylic intraocular lens implantation performed were included in the study. All the holes were in Grade III (250-400 microns) or Grade IV (400microns or more). Holes presented after macular edema, trauma, and ERMs which presented after vein occlusion or diabetic retinopathy were excluded. The study has adhered to the tenets of the Declaration of Helsinki. Permission was obtained from the local ethical committee (358/07.05.2020). Informed consent was obtained from all patients before surgery. All the surgeries were performed by the same surgeon (İbrahim Koçak MD) under local anesthesia. IOL power measurements were made with Aladdin interferometer (Topcon, Tokyo, Japan) Phacoemulsification and hydrophobic acrylic intraocular lens implantations were performed for all patients before vitrectomy. Corneal incisions sutured with 10/0 nylon suture temporarily. 25G peripheral and core vitrectomies were performed first. Then posterior hyaloid was dissected using a high vacuum suction cutter. Brillant blue was applied for 3 minutes. After that, from the superior temporal side, the ILM was grasped with forceps and peeled. Peripheral retina checked for iatrogenic holes and treated if needed. Fluid-air exchange was performed. C3 F8 12% gas was used for tamponade. For macular hole patients, prone face position was advised for a week (Figure1 and Figure2).

After almost three weeks, the gas disappeared, refraction measurements were made by using the Topcon KR-8000 auto refractometer. Preoperative IOL measurements and postoperative refraction measurements were also done by the same devices for control group. Spherical equivalent measurements were obtained. As postoperative refractions,axial lengths and postoperative astigmatic measurements were numerical results, first we performed the Shapiro-Wilks normality test. Due to they were not normally distributed, the Wilcoxon rank test was used for comparison of expected refractions and postoperative results of surgery group and Mann Whitney U test to compare them with the control group refractions. For comparison of the ages of both groups t-test and for sex distribution comparison, chi-square test was used. Mann whitney U test was used for axial lengts and postoperative corneal astigmatism comparison of both groups.

RESULTS

Temporary intraocular pressure elevation was observed in two of them and was controlled by medication. Corneal epithelium of a subject was scrapped because of edema during vitrectomy and treated with a bandage contact lens after the surgery. Postoperative corneal edema was seen in 6 patients. Retinal detachment and endophthalmitis were not seen in any patients.

The keratometric values were preoperatively 43,67D in the combined surgery group and 43,51D in the control group. The mean expected refraction before surgery was -0,09D and the mean refraction after surgery was 0,25D in vitrectomy group. This difference was not significant (p=0.16, p>0.05). The demographics, comparison of axial lengths corneal astigmatism, and post-operative refraction of combined surgery and control group are shown in Table1.

CONCLUSION

It was found in previous studies that axial length was an important factor that effects post operative refraction in

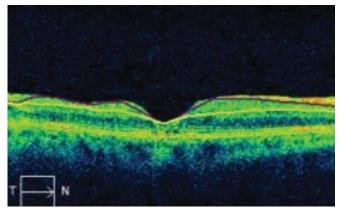

Figure 1: *Preoperative optical coherence tomography image of a macular hole.*

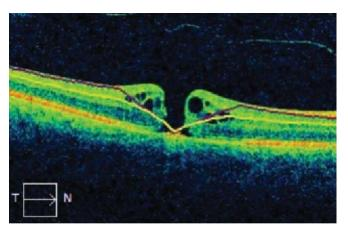

Figure 2: *Postoperative image of the same patient after1 month.*

Table 1. The mean values of age, sex, corneal astigmatism (CA), axial length (AL) and Tostoperative Refraction (FR)					
of surgery group and control group.					
	Age	Sex (F/M)	CA	AL	PR
Surgery group	66,8±7,79	22/21	-0,36±0,79	23,61±0,79	0,27±0,26
Control group	66,61±6,74	23/20	-0,38±0,67	23,24±0,80	0,22±0,46
P value	0,32*	0,82**	0,13***	0,16***	0,4***
*t-test, **Chi-square test, ***Mann Whitney U					

Table 1. The mean values of age sex corneal astigmatism (CA) axial length (AI) and Postonerative Refraction (PR)

cataract patients.^{8,9} These studies were made using ultrasonic biometry. Today, partial coherence interferometer device is generally used. In our study low coherence interferometry was used. This devices makes almost exact measuremetns and they measure AL from corneal apex to retinal pigment epithelium^{10,11}. This may be one of the reasons that why our mean postoperative result was not myopic. .(In our patients, the results that we found greater than -0.50 D were having ALs greater than the mean value that we found. IOL position is an important factor for postoperative refraction. If IOL moves forward 1mm above effective lens position that will give a result of myopia greater than 1.5D.¹²

In pseuduphakics, vitrectomy may result posterior displacement of IOL and it was found that this was more than patients who had cataract surgery only.^{13,14,15} This may explain our small amount of hypermetropia.

However, Patel and colleagues found the opposite that this displacement was anteriorly after combined cataractmacular hole surgery. Their results range was between +1,64D and - 2,5D, used $C_{2}F_{6}$ gas for tamponading agent and mean postoperative refraction was slightly myopic¹⁶. Schweitzer and Hwang found similar results with the previous researcher^{17,18}. But they were used ultrasonic biometry. Manvikar found small amount of hypermetropia after combined cataract-vitrectomy surgery in ERM patients¹⁹. The number of cases in the studies told above were smaller than ours. Some of them were made using ultrasonic biometry and it was found that these biometries were giving more myopic results than optical biometries^{20,21}. Optical biometries uses new generation SRK/T formulas and with this formula prediciton of effective lens position. More precise results were obtained using this formula, especially in longer ALs²².

Our biometry measurements were also made using SRK/T formula. There is not a spesific biometry formula for vitrectomised and gas tamponade used eyes. Replacing aqueous humor instead of vitreus body may also induce myopia and it was adviced to consider this while calculation

of the power for combined phaco-vitreus surgeries²³. If the IOL is not implanted into the capsular bag, implanted into the scleral sulcus, this will also effect the refraction. For all of our subjects, IOL was implanted into the capsular bag. Some of the studies showed that one-piece IOLs moves axially greater than three-piece IOLs ²⁴. The IOLs that we were used were one piece lenses but as we told before, our mean refraction result was not myopic like previous studies. It's a reality that sutureles microsurgery techniques induces smaller amounts of astigmatism²⁵. 25G vitrectomy has no effect on corneal astigmatism²⁶ Temporary corneal sutures in our subjects were removed at the end of the surgery

As a result, in combined phaco-vitrectomy and ILM peeling surgery for idiopathic macular hole and idiopathic epiretinal membrane, postoperative refraction was not different from expected and control group refractions. Low coherence interferometer IOL calculations can be used for these subjects.

Acknowledgement : I thank to İbrahim Koçak MD, shared the patients data with me.

REFERENCES

- 1. Kelly NE, Wendel RT. Vitreous surgery for idiopathic macular holes: Results of a pilot Study. Arch Ophthalmol 1991;109:654-9.
- 2. Pated D, Rahman R, Kumarasamy M. Accuracy of intraocular power estimation in eyes Having phacovitrectomy for macular holes. J Cataract Refract Surg 2007; 33: 1760-62.
- 3. Sousha MA, Yoo SH. Cataract surgery after parsplana vitrectomy. Curr Opin Ophthalmol 2010; 21: 45-9.
- 4. Caiado RR, Magalhaes O, Jr, Badaro E, et al. Effect of lens status in the surgical success of 23-gaugae primary vitrectomy for the management of rhegmatogenous retinal detachment: The Pan American Collaborative Retina Study (PACORES) group results. Retina 2015; 35: 326-33.
- 5. Boulter T, Bernhiesel A, Mammalis C, Zaugg B, Barlow WR, Olson RJ, Pettey JH. Phaco emulsification review: Optimisation of cataract removal in an in-vitro setting. Survey

- Nanvikar SR,Allen D, Steel D.H.W. Optical bioemtry in combined phacovitrectomy. J Cataract Refract Surg 2009; 35: 64-69.
- Rose LT, Moshegov CN. Comparison of the Zeiss IOLMaster and applanation A-scan Ultrasound biometry for intraocular lens calculation. Clin Exp Ophthalmol 2003; 31: 12-124.
- Olsen T. Sources of error in intraocular lens power calculation. J Cataract Refract Surg 1992; 18: 125-9.
- Kriechbaum K, Sacu S, Kiss B, et al. Influence of operator experience on the performance of ultrasound biometry compared to optical biometry before cataract surgery. J Cataract Refract Surg 2003; 29: 1950-55.
- Findl O, Drexler W, Menapace R, Heinzl H, Hitzenberger CK, Fercher AF. Improved prediction of intraocular lens power using partial coherence interferometry. J Cataract Refract Surg 2001; 27: 861-7.
- Olsen T. Improved accuracy of intraocular lens power calculation with the Zeiss IOLMaster. Acta Ophthalmol Scand 2007; 85:84-7.
- Olsen T. Calculation of intraocular lens power: a rewiev . Acta Ophthalmol Scand 2007;85: 472-85.
- Akinci A, Batman C, Zilelioğlu O. Cataract surgery in previously vitrectomized eyes. In J Clin Pract 2008; 62: 770-5.
- Mc Dermott ML, Puklin JE, Abrams GW, Eliott D. Phacoemulsification for cataract following pars plana vitrectomy. Ophthalmic Surg Lasers 1997; 28:558-64.
- 15. Falkner- Radler CI, Benesch T, Binder S. Accuracy of preoperative biometry in vitrectomy combined with cataract surgery for patients with epirretinal membranes and macular holes; result of a postoperative controlled clinical trial. J Cataract Refract Surg 2008;34: 1754-60.
- Patel D, Rahman R, Kumarasamy M. Accuracy of intraocular lens power estimation in eyes having phacovitrectomy for macular holes. J Cataract Refract Surg 2007; 33:1760-2.

- Schweitzer KD, Garcia R. Myopic shift after combined phacoemulsification and vitrectomy with gas tamponade. Can J Ophthalmol 2008; 43:581-3.
- Hwang HS, Jee D. Effects of the intraocular lens type on refractive error following phacovitrectomy with gas tamponade. Curr Eye Res 2011; 36:1148-52.
- Manvikar SR, Allen D, Steel DHW. Optical biometry in combined phacovitrectomy. J Cataract Refract Surg 2009; 35; 64-9.
- Shioya M, Ogino N, Shinjo U. Change in postoperative refractive error when vitrectomy is added to intraocular lens implantation. J Cataract Refract Surg 1997; 23:1217-20.
- Sun HJ, Choi KS. Improving intraocular lens power prediction in combined phacoemulsification and vitrectomy in eyes with macular edema. Acta Ophthalmol
- 22. Kapadia P, Dalal N, Patel N, Chauhan MD. Intraocular lens power calculation formulas in high refractive errors. What to choose and when? Natl J Integr Res Med. 2013;4:33-6.
- Mehdizadeh M, Mowroozzadeh MH. Postoperative induced myopia in patients with combined vitrectomy and cataract surgery. J Cataract Refract Surg 2009; 35:798-9.
- Kim S-W, Oh J, Song J-S, Kim YY, Oh I-K, Huh K. Risk factors of iris posterior synechia formation after phacovitrectomy with three-piece acrylic IOL or single-piece acrylic IOL. Ophthalmologica 2009; 223:222-7.
- 25. Yuen CYF, Cheung BTO, Tsang C-W, Lam RF, Baig NB, Lam DSC. Surgically induced astigmatism in phacoemulsification, pars plana vitrectomy, and combined phacoemulsification and vitrectomy: A comparative study. Eye 2009; 23:576-80.
- 26. Sayed KM, Farouk MM, Katome T, Nagasawa T, Naito T, Mitamura Y. Corneal topographic changes and surgically induced astigmatism following combined phacoemulsification and 25-gauge vitrectomy. Int J Ophthalmol 2017; 10: 72-6.