# Silicone Oil Induced Glaucoma: Risk Factors and Management Results

Houda Lajmi<sup>1</sup>, Amin Zahaf<sup>1</sup>, Ouafi Bouazzeoui<sup>1</sup>, Anis Bekir<sup>1</sup>, Wassim Hmaied<sup>1</sup>

#### ABSTRACT

**Purpose:** Our aim was to describe the risk factors of silicone oil induced glaucoma (SOIG), to discuss the challenges encountered during management as well as its results.

**Material and Methods:** Retrospective study including 120 eyes operated by 23 gauges pars plana vitrectomy with silicone oil (SO) tamponade. All patients had a complete pre- and post-operative assessment. SOIG was defined as a postoperative intra ocular pressure (IOP) greater than 21mmHg for at least 6 weeks. Patients who developed intra ocular hypertension (IOHT) underwent SO removal and were put on medical, laser or surgical treatment if OHT persisted. We studied the risk factors SOIG onset as and IOP control rates with each therapeutical means.

**Results:** SOIG was noted in 45 patients (37,5%). The risk factors found in the univariate study were diabetes (p=0,007), rhegmatogenous retinal detachment (p=0,036), SO presence in the anterior chamber (AC) (p<0,001) and tamponade duration  $\geq 12$  months (p<0,001). In the multivariate study retained only tamponade duration  $\geq 12$  months (OR=13,03). SO was removed after 14,53 ± 8.87 months on average. IOP control was achieved with SO removal in 6 cases (13,33%), medical treatment in 30 cases (77%), selective laser trabeculoplasty (SLT) treatment in 6 cases (13,33%), trabeculectomy in 2 cases (4,44%) and cyclo diode therapy in one case.

**Conclusion:** SOIG is a complication of SO injection that can affect the visual prognosis. Its management is difficult and could requires medical, laser or surgical treatment. Tamponade duration appears to be an important risk factor for SOIG occurrence.

Key-words: Retinal detachment, Silicone oil, Glaucoma, Risk factors, Therapeutics.

# **INTRODUCTION**

Silicone oil (SO) has been widely used in the management of different vitreoretinal diseases, especially retinal detachments (RD) with significant vitreoretinal proliferation (VRP), tractional RD, rhegmatogenous RD with giant tears, or traumatic RD.<sup>1</sup> It ensures a prolonged tamponade compared to gas, rapid functional recovery, and easy postoperative monitoring of the fundus. However, it exposes to complications such as cataracts and band keratopathy. Ocular hypertension (OHT) represents the second most common complication of SO tamponade after cataract.<sup>2</sup> Pupillary block, inflammation, preexisting glaucoma, SO migration into the anterior chamber (AC), and silicone emulsification, have been proposed to explain ocular hypertension onset after SO injection.3 OHT can be transient or chronic, turning into silicone oil-induced glaucoma (SOIG) with optic nerve damages evolving even after SO removal. Many risk factors have been suggested

1- FSI Hospital, ophthalology department, La Marsa, Tunus

such as diabetes, preexisting glaucoma or SO tamponade duration.<sup>4</sup> Identifying them is essential to depict patients who are more exposed to develop SOIG.

SOIG management is challenging because it often requires aggressive medical and surgical treatment. The results however remain unpredictable.

Our study aimed to describe the risk factors of silicone oil induced glaucoma (SOIG), to discuss the challenges encountered during management as well as its results.

# MATERIAL AND METHODS

We carried out a retrospective study, involving 120 eyes of 120 patients followed in our department between January 2010 and December 2019. All patients were followed up until the removal of SO. We included patients presenting rhegmatogenous RD with advanced VRP, diabetic tractional RD, inflammatory RD, vitreous hemorrhage and

Ret-Vit 2022; 31: 140-144

DOI:10.37845/ret.vit.2022.31.24 Correspondence Adress: Houda Lajmi FSI Hospital, ophthalology department, La Marsa, Tunus Phone: +92 162 252 9480 E-mail: houda.lajmi@gmail.com patients with at least six months of follow up after silicone removal.

We did not included patients presenting iris rubeosis, preoperative glaucoma or ocular hypertension, recurrent retinal detachment, early postoperative OHT and insufficient postoperative follow-up.

# Preoperative assessment

The patients' medical records were reviewed for age, gender, medical and surgical history. A complete preoperative examination was performed to determine the best-corrected visual acuity (BCVA), lens status, RD type and characteristics (location, extension, macula status, associated retinal tears, and the extension of the fibrovascular membranes), or associated complications such as rubeosis, **neovascular glaucoma and vitreous hemorrhage**. B-scan ultrasonography was performed each time the fundus was not accessible.

## Surgical procedures

All surgeries were performed by the same experienced surgeon. They were conducted under general anesthesia. The 23 G pars plana vitrectomy (PPV) was performed with the Stellaris Vitreoretinal Surgical System (Bausch & Lomb Incorporated, Bridgewater, NJ, USA) and a wideangle viewing system. Additional procedures such as membrane segmentation and delamination, perfluorocarbon liquid injection (DK-line), endophotocoagulation, cryoretinopexy, scleral buckle, relaxing retinotomy, were associated, depending on the state of the retina. SO with 1,000-cSt viscosity was used in all cases.

#### **Post-operative assessment**

Patients were examined on postoperative day one, 1 week, and 1 month after surgery, then every 3 months. At each visit, a complete examination was performed, including the BCVA measurement, slit-lamp biomicroscopy examination, intraocular pressure (IOP) measurement using applanation tonometry, and fundus examination with a three-mirror lens. Glaucoma was defined as postoperative IOP of 21 mmHg during six weeks or more. Topical antiglaucoma medications were automatically started as soon as postoperative OHT was detected. In cases of insufficient IOP control, additional glaucoma surgery or a selective laser trabeculoplasty was performed. The studied risk factors were pre-operative risk factors (such as diabetes, myopia, pseudophakia and the surgical indication), intraoperative risk factors such as dditional procedures, and post-operative risk factors such as tamponade duration≥ 12 months and silicone oil emulsification in the anterior chamber.

IBM SPSS v25.0 (Chicago, IL, USA) was used for the statistical study. The categorical variables were tested for association with the incidence of elevated IOP using the  $\chi^2$  test for univariate analysis. The continuous variables were compared between the two groups using Student's *t* test. Multivariate analysis was then used to control for confounding factors and calculate the relative risks for the incidence of ocular hypertension. *P* < 0.05 was considered statistically significant.

# RESULTS

Our study included 120 eyes from 120 patients undergoing 23 G PPV with SO tamponade. The mean follow-up was  $24.20 \pm 16.08$  months (from six months to 8 years). Preoperative characteristics were reported in Table 1.

The mean value of the intraocular pressure was  $12.825 \pm 1.93$  mmHg (from 8 to 16 mmHg) and the iridocorneal angle was opened in all cases. Indication for surgery was: Diabetic tractional RD in 30 eyes (25%), VH in 32 eyes (26.50%), traumatic RD in one eye, inflammatory RD in 3 eyes (2.5%) and rhegmatogenous RD in 54 eyes (45%) including ten cases of pseudophakic RD (8.33%), ten cases of high myopia RD (8.33%), two cases of giant retinal tear detachment, three cases of macular hole-related RD.

RD extended to one quadrant in 20 eyes (22.7%), two quadrants in 43 eyes (48.9%), and three quadrants in 11 eyes (12.5%). A total retinal detachment was found in 14 eyes (15.9%). Retinal breaks were found in 49 eyes with RD (89%) and preoperative macular detachment was found in 57 eyes (64,77%). Table 2 summarized the additional procedures.

Intraoperative complications were iatrogenic retinal breaks in five eyes (4,17%), and VH in 17 eyes (14,17%) with proliferative diabetic retinopathy.

Table 1: Preoperative characteristics.		
Characteristics	Results	
Age	$57.39 \pm 10.59$ years	
	(from 8 to 85 years)	
Sex Ratio (M/F)	2.75	
General medical history		
Diabetes	72 patients (60%)	
Arterial hypertension	49 patients (41%)	
Ophthalmological history		
Myopia	16 eyes (13.33%)	
Proliferative Diabetic	58 eyes (48.33%)	
retinopathy	29 eyes (24.16%)	
Pseudophakia		

Table 2: Intraoperative additional procedures.			
Procedure	Patients'number	Pourcentage	
Cataract surgery	19	15,83%	
Segmentation	75	62,5%	
Cryoretinopexy	4	3,33%	
Epiretinal membrane removal	67	55,83%	
Endo-photocoagulation	100	83,33%	
Perfluocarbone liquid injection	72	60%	

Postoperative complications were band keratopathy in six eyes (5%), cataract in 35 eyes (29,17%), inflammation in 11 eyes (9,16%), rubeosis iridis in three eyes of diabetic patients operated for tractional RD, and SO emulsification in the anterior chamber in 26 eyes (21,7%) (Figure 1).

SOIG was noted in 45 eyes (37,5%). The average delay of OHT onset was 2,9  $\pm$ 2,55 months (from six weeks to ten months). The average IOP was 26.13  $\pm$  5.48 Hg mm with (from 21 to 43 mm Hg).

Risk factors that significantly correlated with SOIG were diabetes (p=0,009), rhegmatogenous RD (p=0,047), the presence of SO in the anterior chamber (p<0,001), SO tamponade duration  $\geq 12$  months (p<0,001). The multivariate analysis, retained only an SO tamponade duration  $\geq 12$  months as a risk factors for IOH (p<0,001, OR=13,03 [3,565; 47,635])..

Concerning SOIG management, the medical treatment permitted IOP control 1 in 80% of patients before SO removal, the average IOP achieved was  $17.6 \text{mm} \pm 4.67 \text{ Hg}$ .

SO removal delay after an average of  $14.53 \pm 8.87$  months

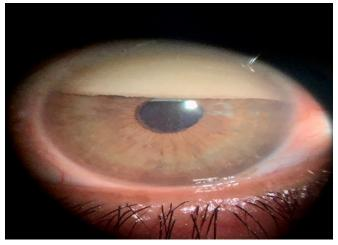

**Figure 1:** anterior chamber emulsified silicone in a patient presenting SOIG before SO removal.

(from 5 months to 48 months). Cataract surgery was associated in nine eyes (20%) with SOIG and in five eyes (15%) without SOIG. Trabeculectomy associated with SO removal, was performed in one patient with a resistant SOIG.

After silicone removal, 39 patients (86.67%) kept an OHT, the IOP was controlled by medical treatment in 30 patients (77% of cases). Six patients underwent a selective laser trabeculoplasty (SLT), one patient underwent a transscleral diode laser cyclophotocoagulation and two patients underwent trabeculectomy. The IOP decreased in all cases.

# DISCUSSION

SOIG is a difficult management glaucoma. Its mechanism is not clear and silicone oil removal does not allow in many cases IOP control. In our series, we defined the SOIG as an IOP of 21 mmHg or more persisting at least six weeks after SO injection. SOIG was noted in 45 patients (37,5%) after 2,9  $\pm$ 2,55 months on average. In other studies, this prevalence ranged between 4.8% and 48%.<sup>4-10</sup> This variability is due to SOIG definition and exclusion criteria, such as pre-existing glaucoma or surgical indications.

Regarding risk factors, many studies found that diabetic patients are more likely to develop SOIG.<sup>5,6,11</sup> However, De Corral and Jabbour<sup>4,12</sup> found that diabetes was associated with a lower risk of SOIG, and that may be explained by the detachment of the ciliary body and the aqueous hyposecretion consequent to the chronic traction exerted by the anterior vitreous base. Similar results were found after PPV without SO injection where pseudophakic diabetics developed less ocular hypertension than nondiabetic patients.<sup>13</sup>

Higher IOP preoperatively was also associated with SOIG.<sup>4,6,8,14,15</sup> According to the Silicon Oil Study, preexisting glaucoma multiplied the risk by a factor of three. Therefore, a detailed clinical assessment searching for glaucoma signs in both eyes is recommended prior to the surgery.<sup>8</sup>

For Jabbour <sup>4</sup> the detachment type might affect the onset of SOIG. Eyes with rhegmatogenous retinal detachment were at high risk of OHT compared with eyes with tractional retinal detachment. Literature data are however scarce, and this association needs to be demonstrated.

Pseudophakic eyes were found to be at risk to develop SOIG either by emulsified silicone passing more easily between the zonules of pseudophakic eyes or using YAG capsulotomy. A significant association between AC SO and SOIG was found in many studies,<sup>6,11,16,17</sup> explained by the mechanical obstruction of the trabeculum by silicone

droplets decreasing its filtration capacity. <sup>14</sup> Avitabile et Al, by tracking and quantifying AC SO using UBM, found a direct correlation between the emulsified SO (measured in mm) and the onset of OHT.<sup>18</sup> The emulsified SO rate was more important in pseudophakic and aphakic eyes than in phakic ones.

Some studies found that the lighter the SO was, the higher the risk of earlier emulsification was, and that explains the higher prevalence of SOIG in patients receiving 1,000cSt SO compared with 5,000-cSt SO.<sup>4</sup> Emulsification risk increased with the delay of SO removal in many studies.<sup>19-21</sup> In our multivariate analyses, we retained only the duration of tamponade longer than 12 months (OR=13,03) as a risk factor of SOIG onset. Knowing these risk factors helps to optimize our follow-up to depict earlier OHT onset in exposed patients and to begin on time the treatment of this challenging glaucoma.

Removal of silicone oil is the surgical method used initially to reduce IOP when medical

treatment no longer permits control. IOP control rate after SO removal reaches 57%.<sup>22,24</sup> The benefit of SO removal is time-dependent, removal moment must be chosen carefully to avoid the risk of retinal detachment recurrence and SO tamponade complications. Literature data do not indicate precisely SO removal delay, but it seems logical to intervein between three and six months. In our study, the silicone was removed on average after 14,53  $\pm$  8.87 months, which permitted IOP control in 6 cases (13,33%). After SO removal, the medical treatment permitted IOP control in 30 cases (77%) with monotherapy in 50 % of cases, similarly to al Jazzaf and Honovar's results.<sup>5</sup>

Other options such as laser or surgical treatments are used in case of IOP control failure with the methods mentioned above. The success rate of trabeculectomy varied between 36.7% and 55%,<sup>25,26</sup> it appears to be lower than in the other refractory glaucoma types (congenital or neovascular glaucoma). The main limiting factors were inflammation, trabecular meshwork and drainage bubble infiltration by silicone droplets, tamponade duration, and conjunctival scarring.<sup>27</sup> Moltano and Ahmed implants achieved success rates of 60% and 76 %.<sup>5,27</sup> However technical difficulties due to extensive conjunctival scarring from multiple previous operations, have limited the use of drainage surgery.

Cyclo-destruction methods especially cyclo diode laser therapy proved their interest in SOIG control. IOP control was obtained in 44% to 81.1 %.<sup>6,28,30</sup> It allowed reducing anti glaucomatous medication in many series.<sup>28,31</sup> Despite the limited publications, SLT appears to be a promising technique in SOIG treatment. Alkin<sup>32</sup> obtained an IOP<21mmHg in 91% of cases with a follow-up of six months. Zhang's IOP control rate was 59.5% with an IOP decrease of 4.7 mmHg, and a decrease of antiglaucomatous eye drops from 2.17 to 1.25.<sup>33</sup> In our series, IOP control was obtained with SLT in 6 cases (13,33%), trabeculectomy in 2 cases (4,44%), and cyclo diode therapy in one case.

## CONCLUSION

SOIG is a complication of SO tamponade that can affect the visual prognosis. Its management is difficult and could require medical, laser or surgical treatment. The duration of the tamponade appears to be an important risk factor. IOP should be monitored regularly and for a long period in all patients especially in those presenting risk factors.

### REFERENCES

- Scott IU, Flynn HW, Lai M, et al: First operation anatomic success and other predictors of postoperative vision after complex retinal detachment repair with vitrectomy and silicone oil tamponade. Am J Ophthalmol 2000;130:745-50.
- Romano V, Cruciani M, Semeraro F, et al: Development of ocular hypertension secondary to tamponade with light versus heavy silicone oil: a systematic review. Indian J Ophthalmol 2015;63:227-32.
- Wang L, Liu J, Lu T: Clinical analysis of early and mid-late elevated intraocular pressure after silicone oil injection. Eye Sci 2014;29:85-9.
- 4. Jabbour E, Azar G, Antoun J, et al: Incidence and risk factors of ocular hypertension following pars plana vitrectomy and silicone oil injection. Ophthalmologica 2018;240:129-34.
- Al Jazzaf AM, Netland PA, Charles S: Incidence and management of elevated intraocular pressure after silicone oil injection. J Glaucoma 2005;14:40-6.
- 6. Honavar SG, Goyal M, Majji AB, et al: Glaucoma after pars plana vitrectomy and silicone oil injection for complicated retinal detachments. Ophthalmology 1999;106:169-76
- 7. Hu SQ, Jin HY, Wang Y, et al: Factors of retinal re-detachment and visual outcome after intraocular silicone oil removal in silicone oil-filled eyes. Curr Eye Res 2020;45:742-8.
- Silicone Oil Study Group of Sankara Nethralaya: Use of silicone oil in the management of complex retinal detachment an indian experience. Int Ophthalmol 2004;25:129-42.
- 9. Levasseur SD, Schendel S, Machuck WA, et al: High-density silicone oil densiron-68 as an intraocular tamponade for primary inferior retinal detachments. Retina 2013;33:627-33.
- Li W, Zheng J, Zheng Q, et al: Clinical complications of densiron 68 intraocular tamponade for complicated retinal detachment. Eye 2010;24:21-8.
- 11. Jonas JB, Knorr HL, Rank RM, et al: Intraocular pressure and silicone oil endotamponade. J Glaucoma 2001;10:102-8.
- 12. De Corral LR, Cohen SB, Peyman GA : Effect of intravitreal silicone oil on intraocular pressure. Ophthalmic Surg 1987;18:446-9.

- Lalezary M, Kim SJ, Jiramongkolchai K, et al: Long-term trends in intraocular pressure after pars plana vitrectomy. Retina 2011; 31: 679-85
- Nguyen QH, Lloyd MA, Heuer DK, et al: Incidence and management of glaucoma after intravitreal silicone oil injection for complicated retinal detachments. Ophthalmology 1992;99:1520-6.
- Mendoza AJ, Fernandez CF, Arevalo J: Glaucoma after pars plana vitrectomy and silicone oil injection for complicated retinal detachments. Invest Ophthalmol Vis Sci 2003;44:3314-7.
- Malhotra S, Mandal P, Agarwal D: Outcome of glaucoma after vitrectomy and silicone oil injection for complicated retinal detachments. J Evol Med Dent Sci 2014;3: 2389-94.
- La Heij EC, Hendrikse F, Kessels AG: Results and complications of temporary silicone oil tamponade in patients with complicated retinal detachments. Retina 2001;21:107-14
- Avitabile T, Bonfiglio V, Cicero A, et al: Correlation between quantity of silicone oil emulsified in the anterior chamber and high pressure in vitrectomized eyes. Retina 2002;22:443-8.
- Henderer JD: Elevated intraocular pressure and hypotony following silicone oil retinal tamponade for complex retinal detachment: incidence and risk factors. Arch Ophthalmol 1999;117:189.
- Marti M, Walton R, Böni C, et al: Increased intraocular pressure is a risk factor for unexplained visual loss during silicone oil endotamponade. Retina 2017;37:2334-40.
- Scheerlinck LM, Schellekens PA, et al: Incidence, risk factors, and clinical characteristics of unexplained visual loss after intraocular silicone oil for macula-on retinal detachment. Retina 2016;36:342-50.
- 22. Moisseiev J, Barak A, Manaim T, et al: Removal of silicone oil in the management of glaucoma in eyes with emulsified silicone. Retina 1993;13:290-5.
- Franks WA, Leaver PK: Removal of silicone oil rewards and penalties. Eye 1991;5:333-7.

- 24. Nowack C, Lucke K, Laqua H: Removal of silicone oil in treatment of so-called emulsification glaucoma. Ophthalmologe 1992;89:462-4
- Nicolai M, Lassandro N, Franceschi A, et al : Intraocular pressure rise linked to silicone oil in retinal surgery: a review. Vision 2020;4:36.
- 26. Singh D, Chandra A, Sihota R, et al: Long-term success of mitomycin-augmented trabeculectomy for glaucoma after vitreoretinal surgery with silicone oil insertion: a prospective case series. Retina 2014;34:123-8
- 27. Wu L, Berrocal MH, Rodriguez FJ, et al : Intraocular pressure elevation after uncomplicated pars plana vitrectomy: results of the pan american collaborative retina study group. Retina 2014;34:1985-9.
- Pakravan M, Yazdani S, Shahabi C, et al: Superior versus inferior Ahmed glaucoma valve implantation. Ophthalmology 2009;116:208-13.
- Sivagnanavel V, Ortiz Hurtado A, Williamson TH: Diode laser trans-scleral cyclophotocoagulation in the management of glaucoma in patients with long-term intravitreal silicone oil. Eye 2005;19:253-7.
- Bloom PA, Tsai JC, Sharma K, et al: "Cyclodiode": trans-scleral diode laser cyclophotocoagulation in the treatment of advanced refractory glaucoma. Ophthalmology 1997;104:1508-20.
- Han SK, Park KH, Kim DM, et al: Effect of diode laser transscleral cyclophotocoagulation in the management of glaucoma after intravitreal silicone oil injection for complicated retinal detachments. Br J Ophthalmol 1999;83:713-7.
- 32. Alkin Z, Satana B, Ozkaya A, et al: Selective laser trabeculoplasty for glaucoma secondary to emulsified silicone oil after pars plana vitrectomy: a pilot study. Biomed Res Int 2014;2014: 469163.
- Zhang M, Li B, Wang J, et al: Clinical results of selective laser trabeculoplasty in silicone oil-induced secondary glaucoma. Graefes Arch Clin Exp Ophthalmol 2014;252:983-7.